Tibia and Fibula



***Anterior View,
Left Tibia***



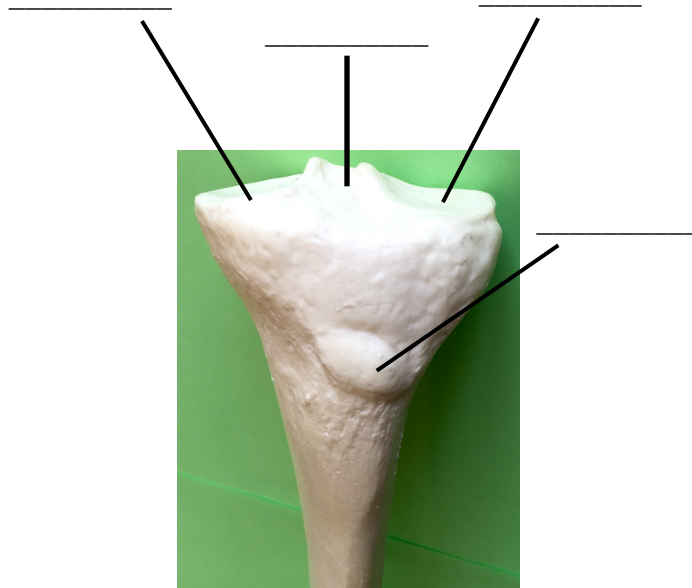

***Anterior View,
Left Tibia
Proximal End***



***Anterior View,
Left Fibula***