Medial Pectoral Nerve Left



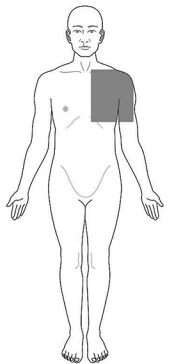

Photography/Graphic Design: Richard Gatt®
Research/Preparation: Paulina Ross