IDENTIFY THE EPITHELIUM



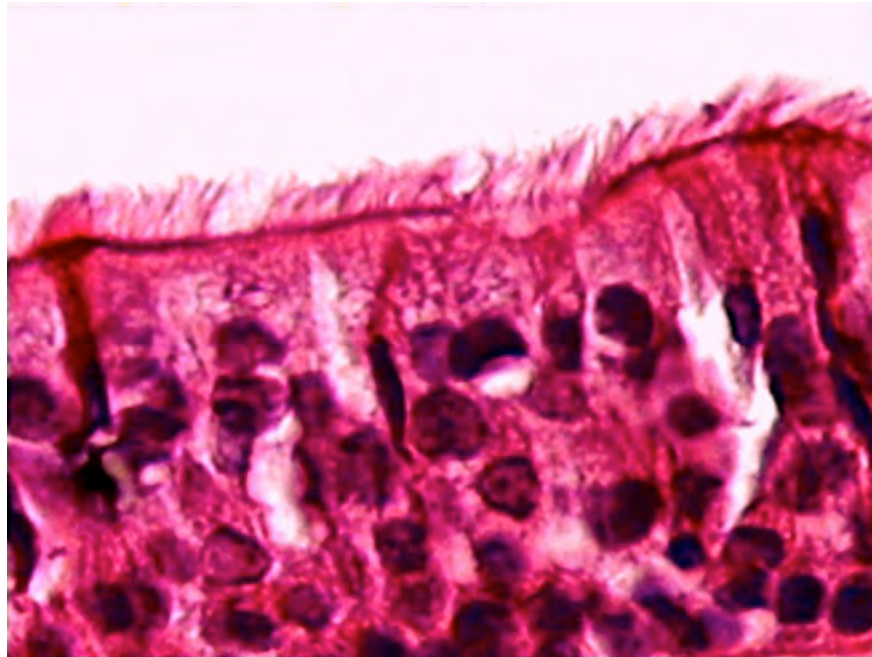

PSEUDOSTRATIFIED COLUMNAR EPITHELIUM

IDENTIFY THE EPITHELIUM

Histology Lab Part 1: Slide 8



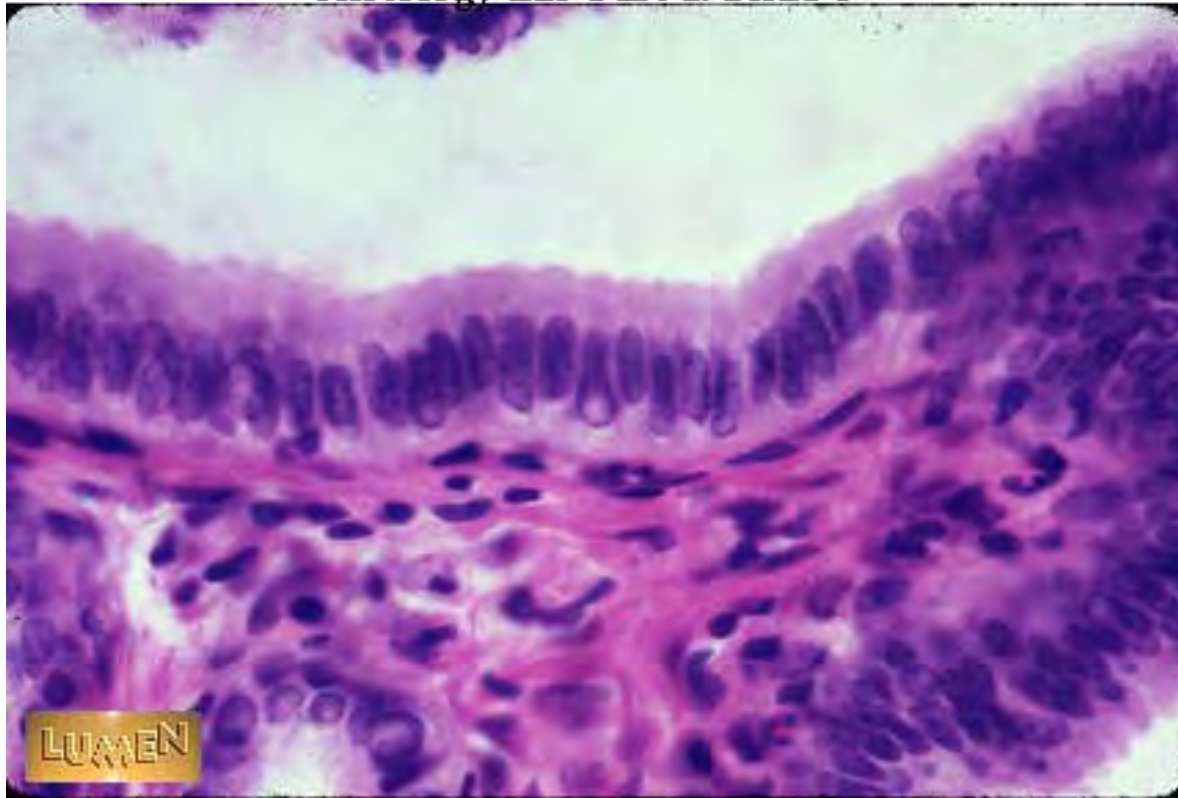

SIMPLE COLUMNAR EPITHELIUM

IDENTIFY THE EPITHELIUM



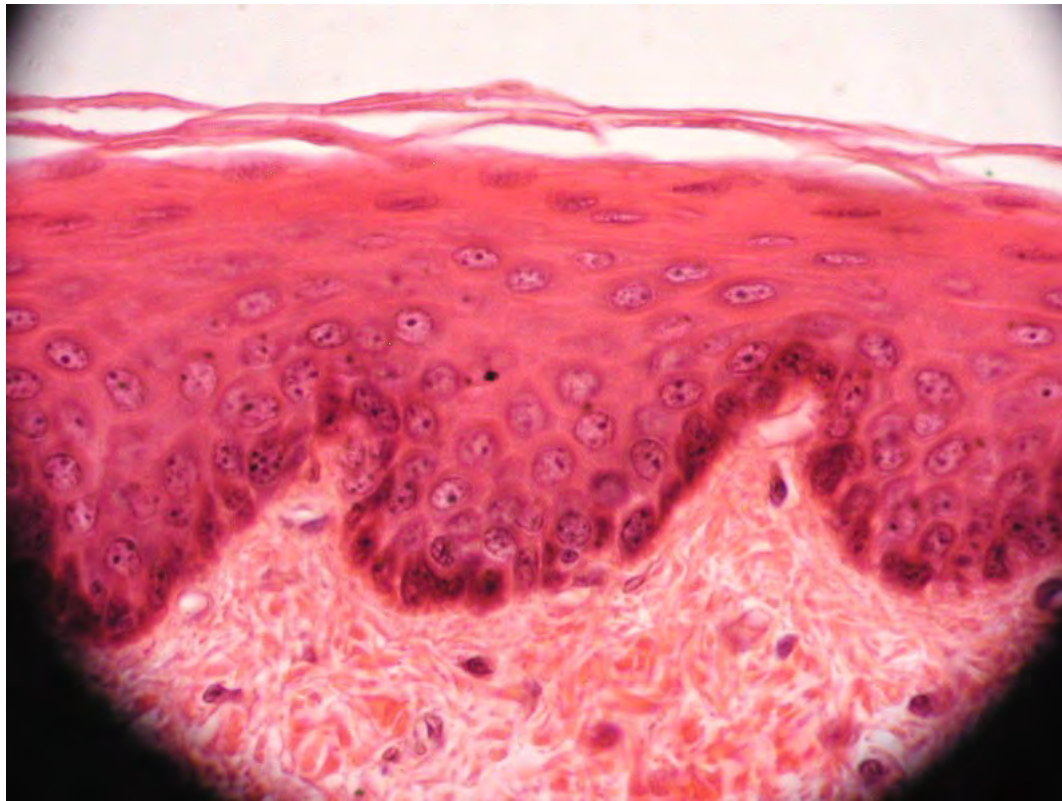

STRATIFIED SQUAMOUS EPITHELIUM

IDENTIFY THE EPITHELIUM



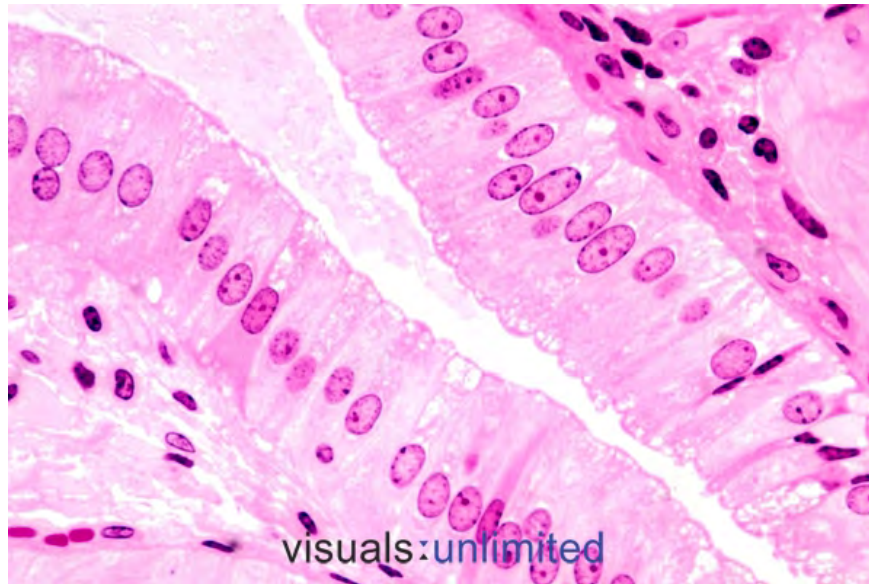

SIMPLE COLUMNAR EPITHELIUM

IDENTIFY THE EPITHELIUM



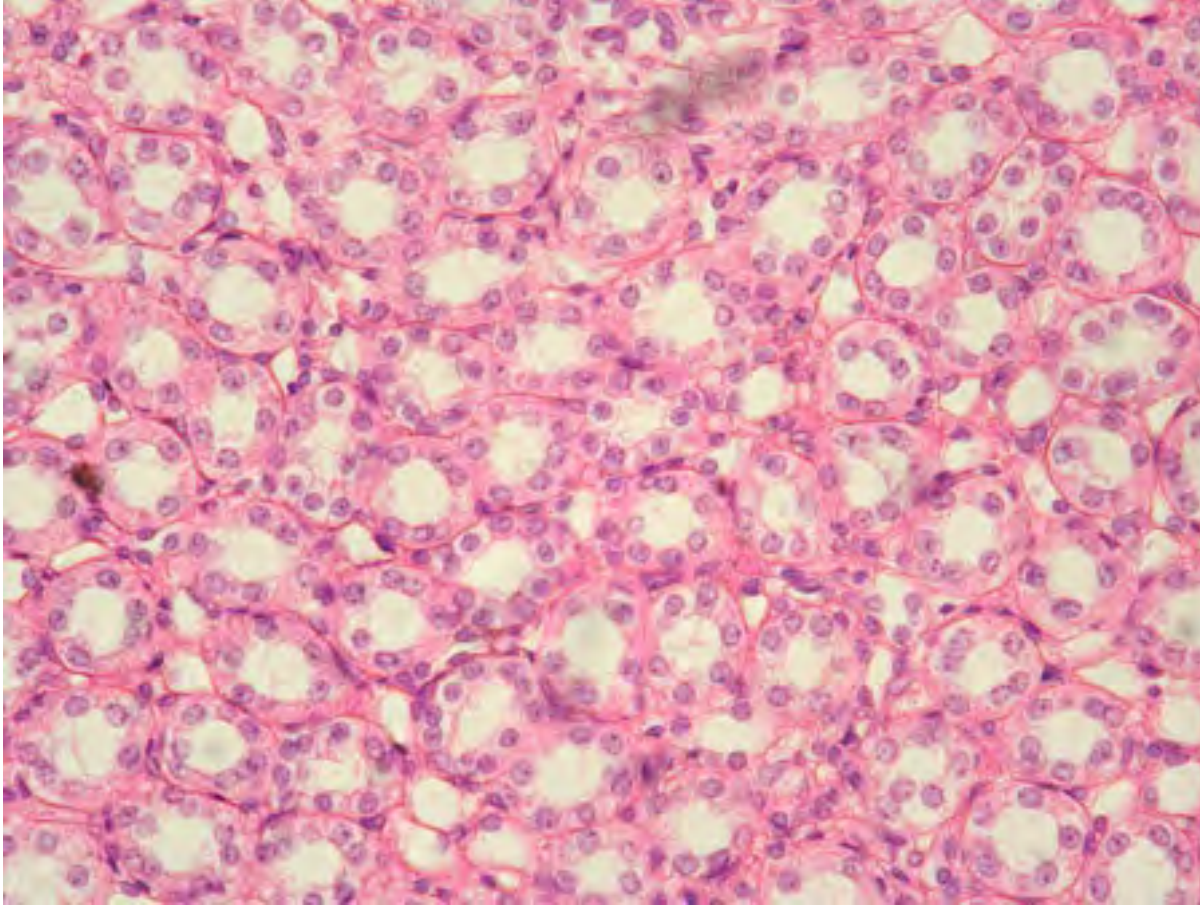

SIMPLE CUBOIDAL EPITHELIUM

IDENTIFY THE EPITHELIUM



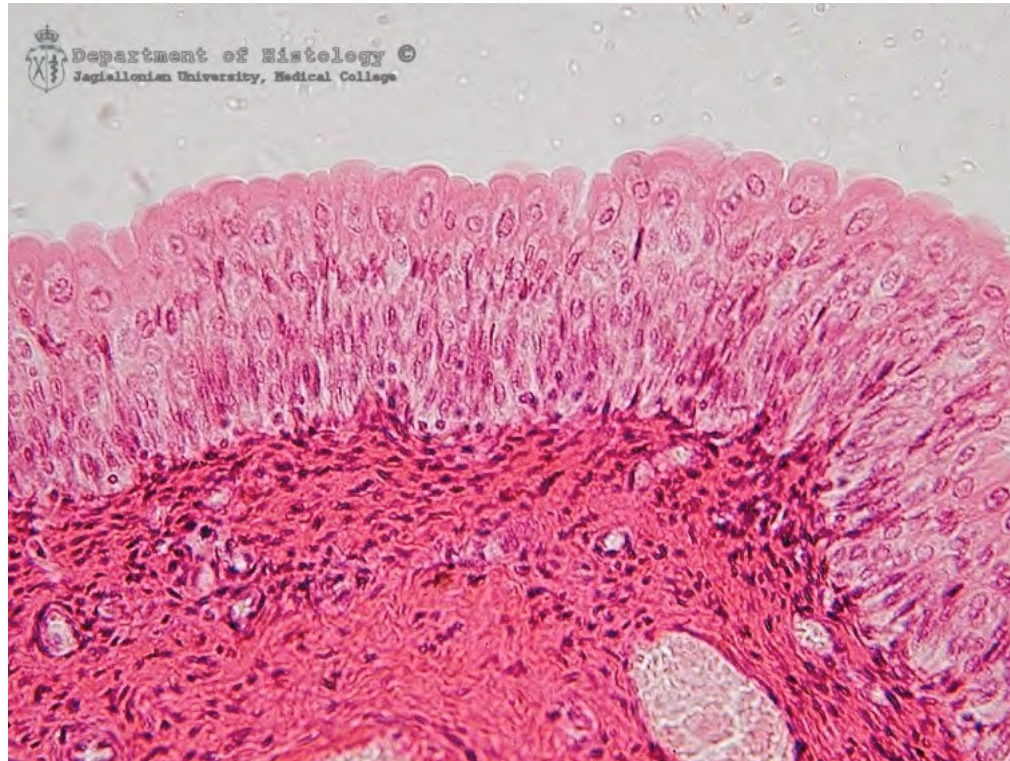

TRANSITIONAL EPITHELIUM

IDENTIFY THE EPITHELIUM



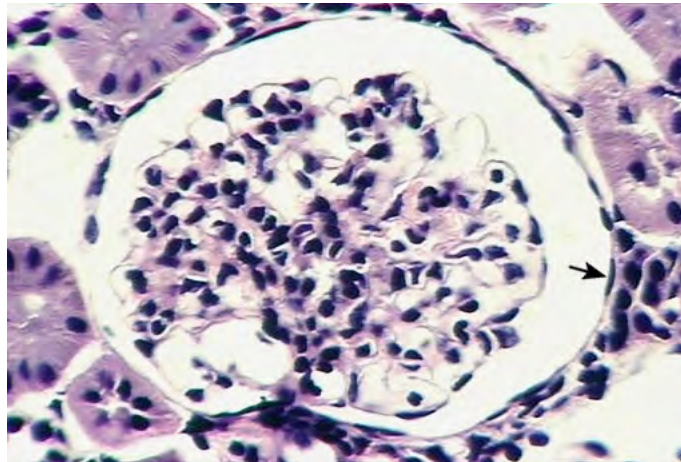

SIMPLE SQUAMOUS EPITHELIUM

IDENTIFY THE EPITHELIUM



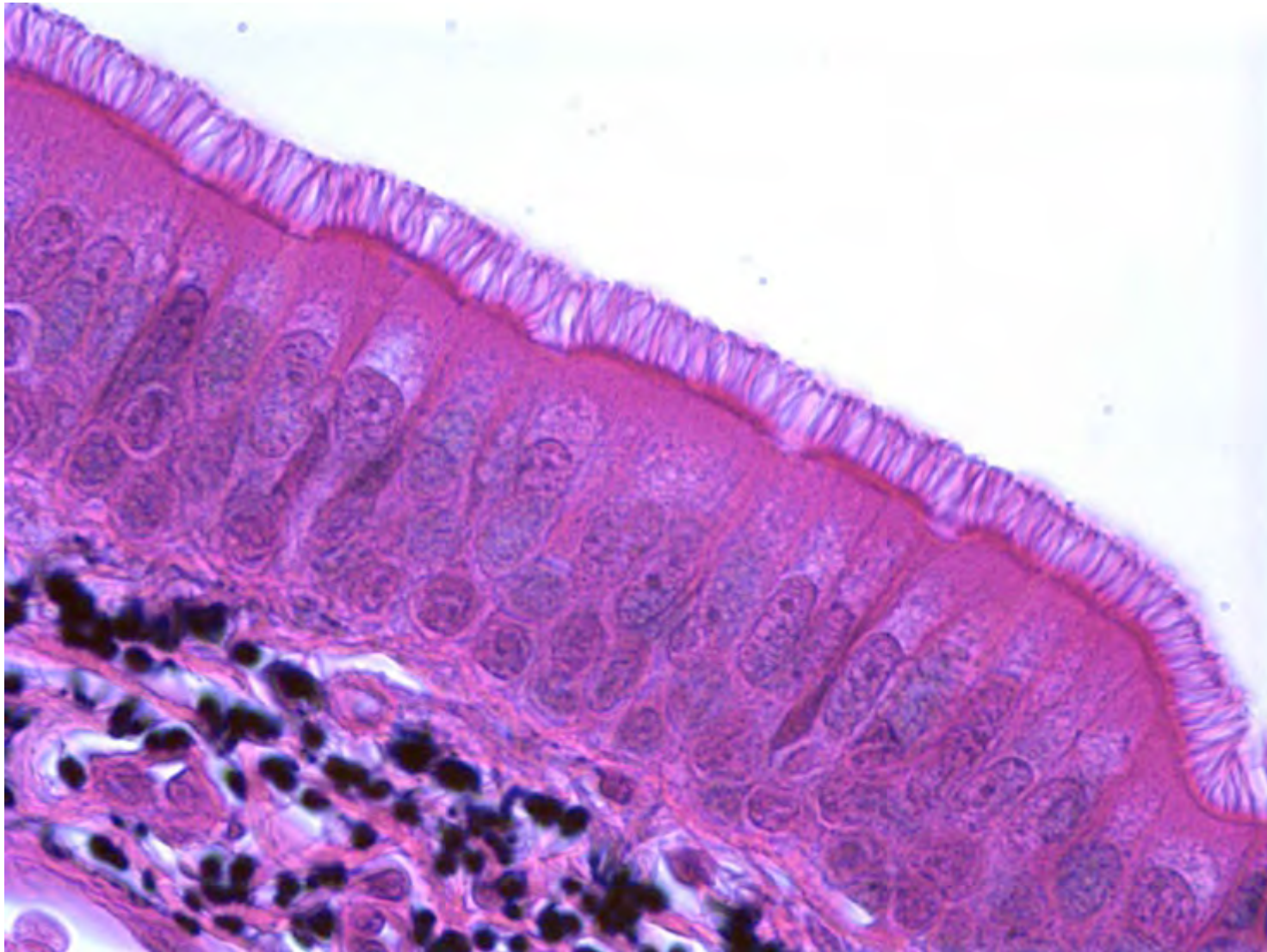

PSEUDOSTRATIFIED COLUMNAR EPITHELIUM

IDENTIFY THE EPITHELIUM



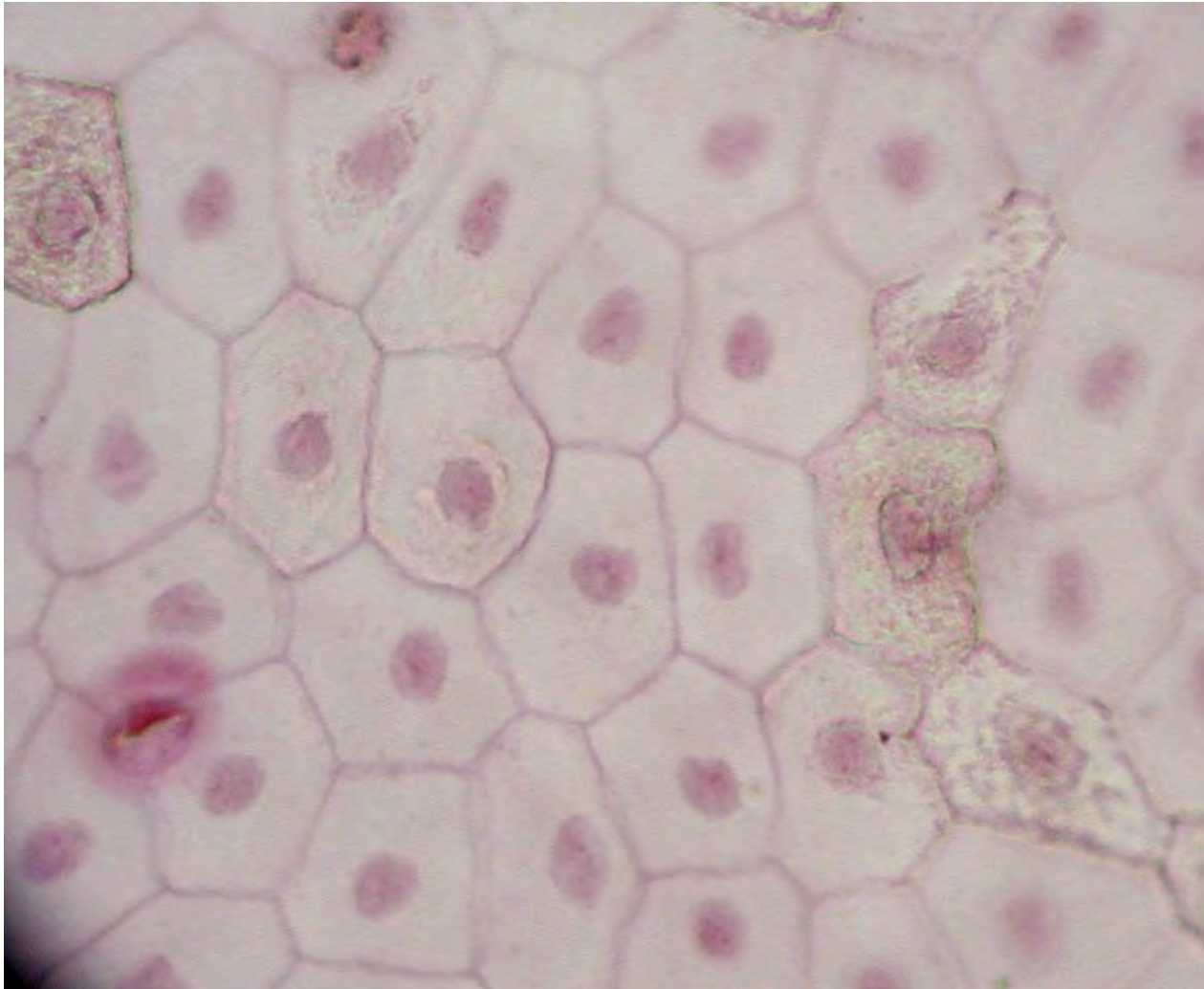

SIMPLE SQUAMOUS EPITHELIUM

Identify the tissue.



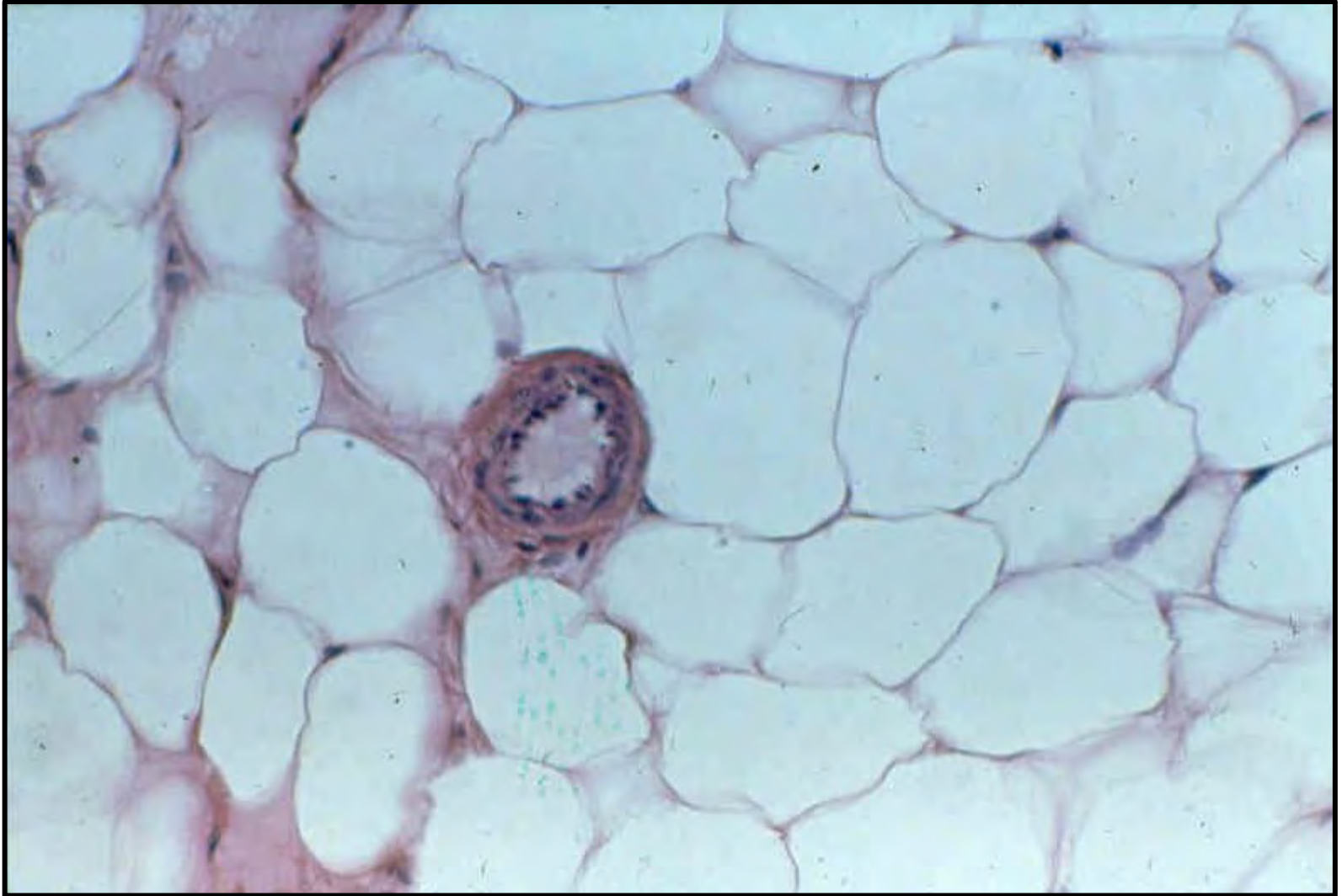

Adipose CT

Identify the tissue.

Histology Lab Part 3: Slide 8



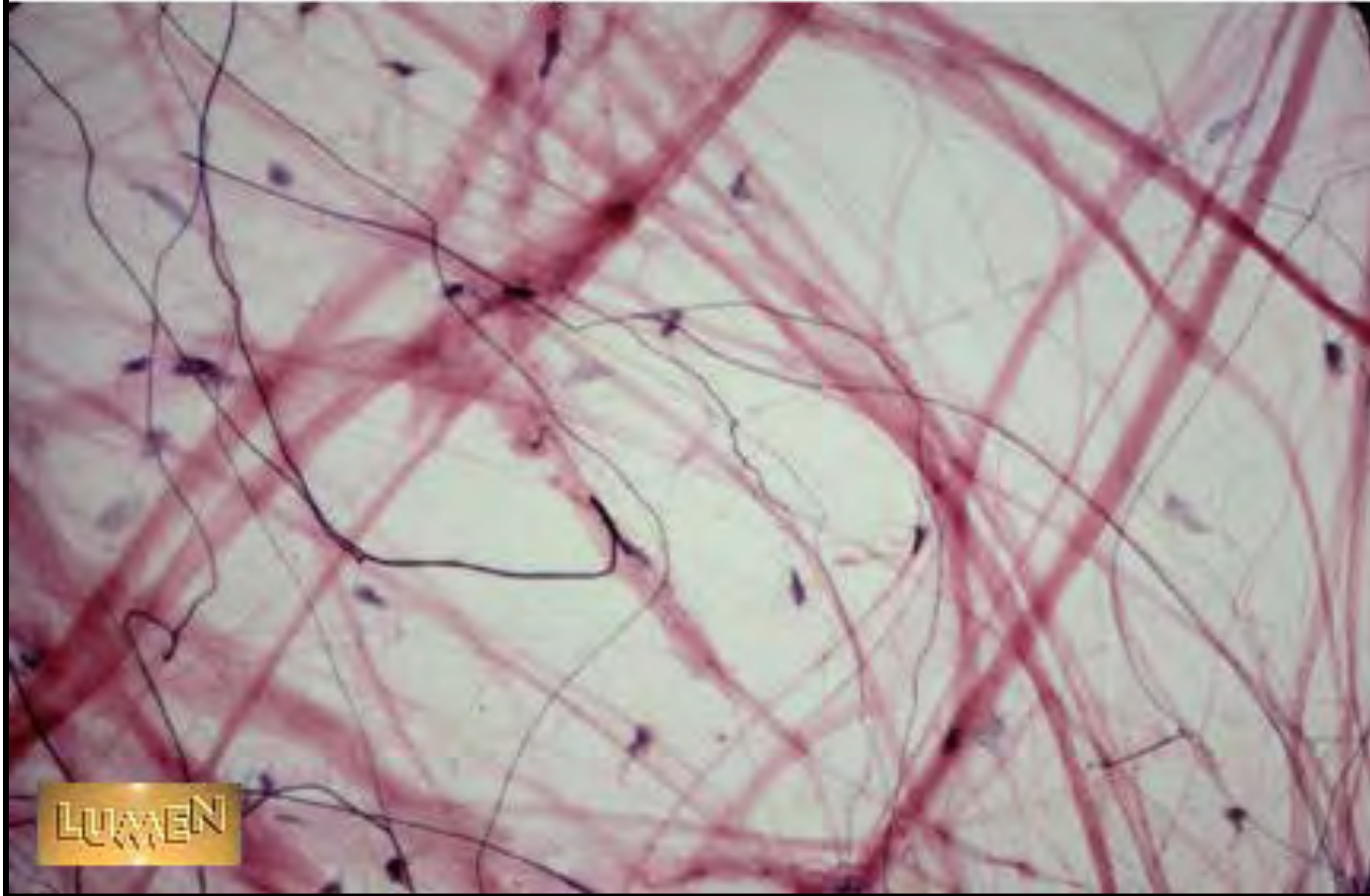

Areolar CT

Identify the tissue.



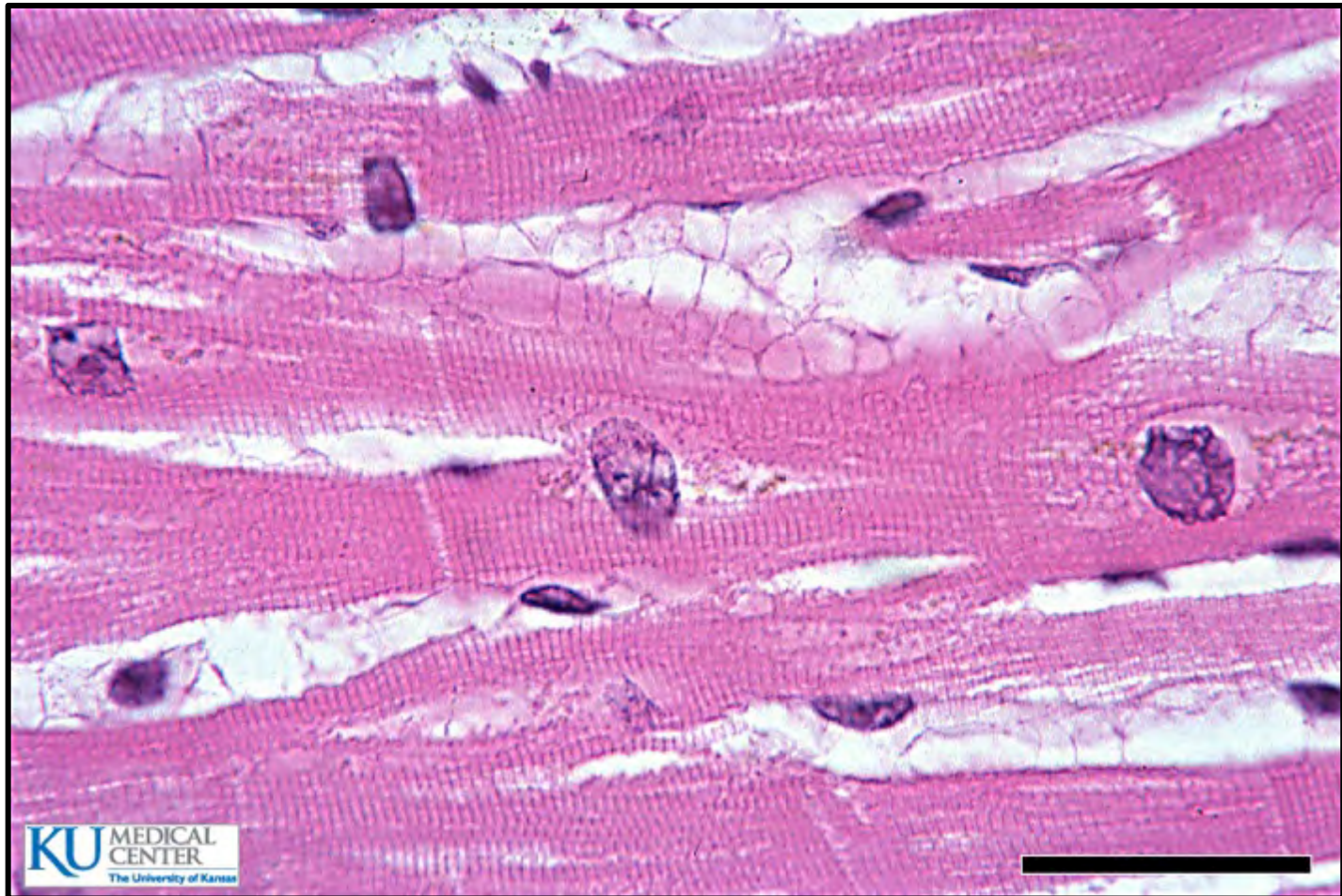

Cardiac Muscle

Identify the tissue.



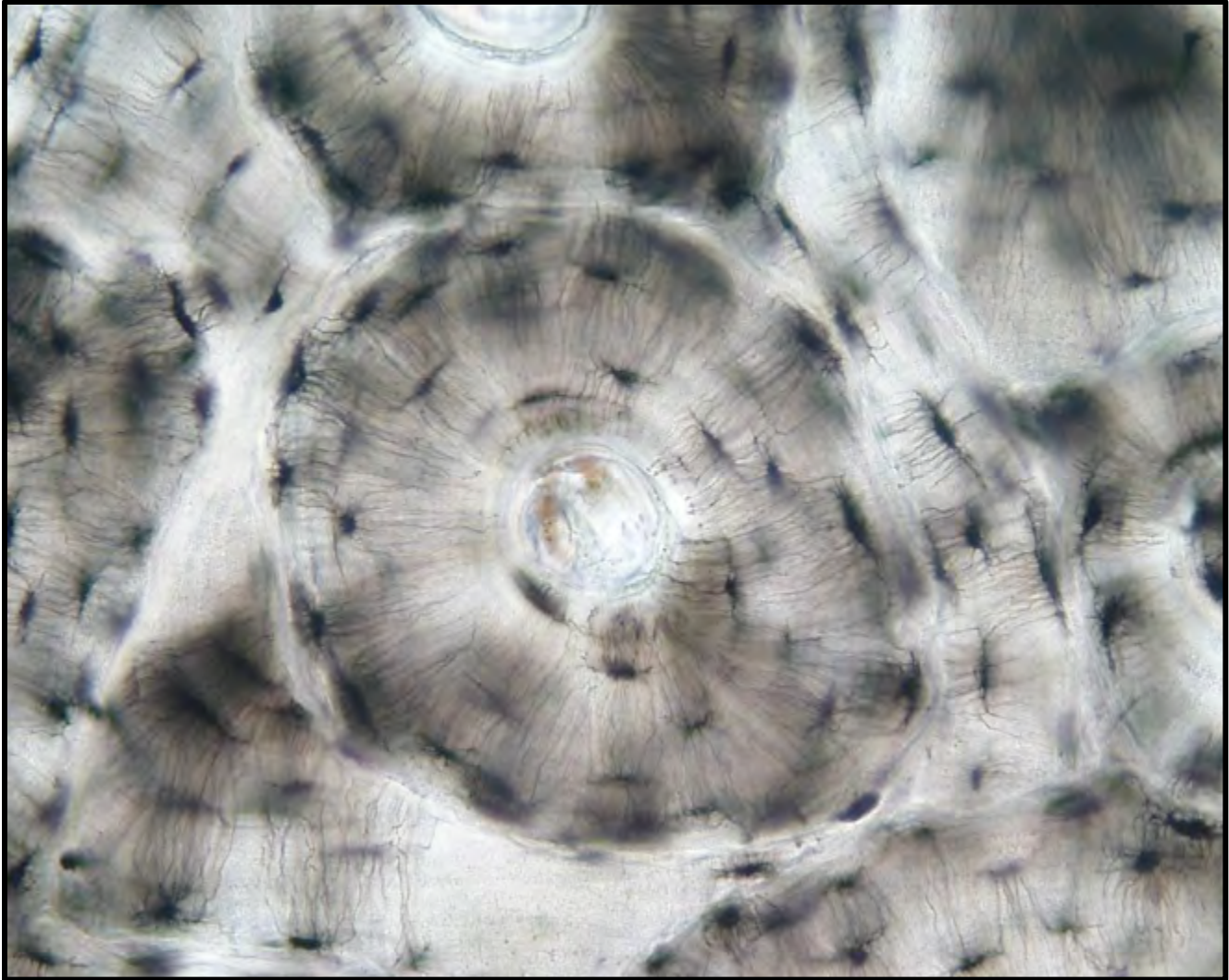

Compact bone

Identify the tissue.



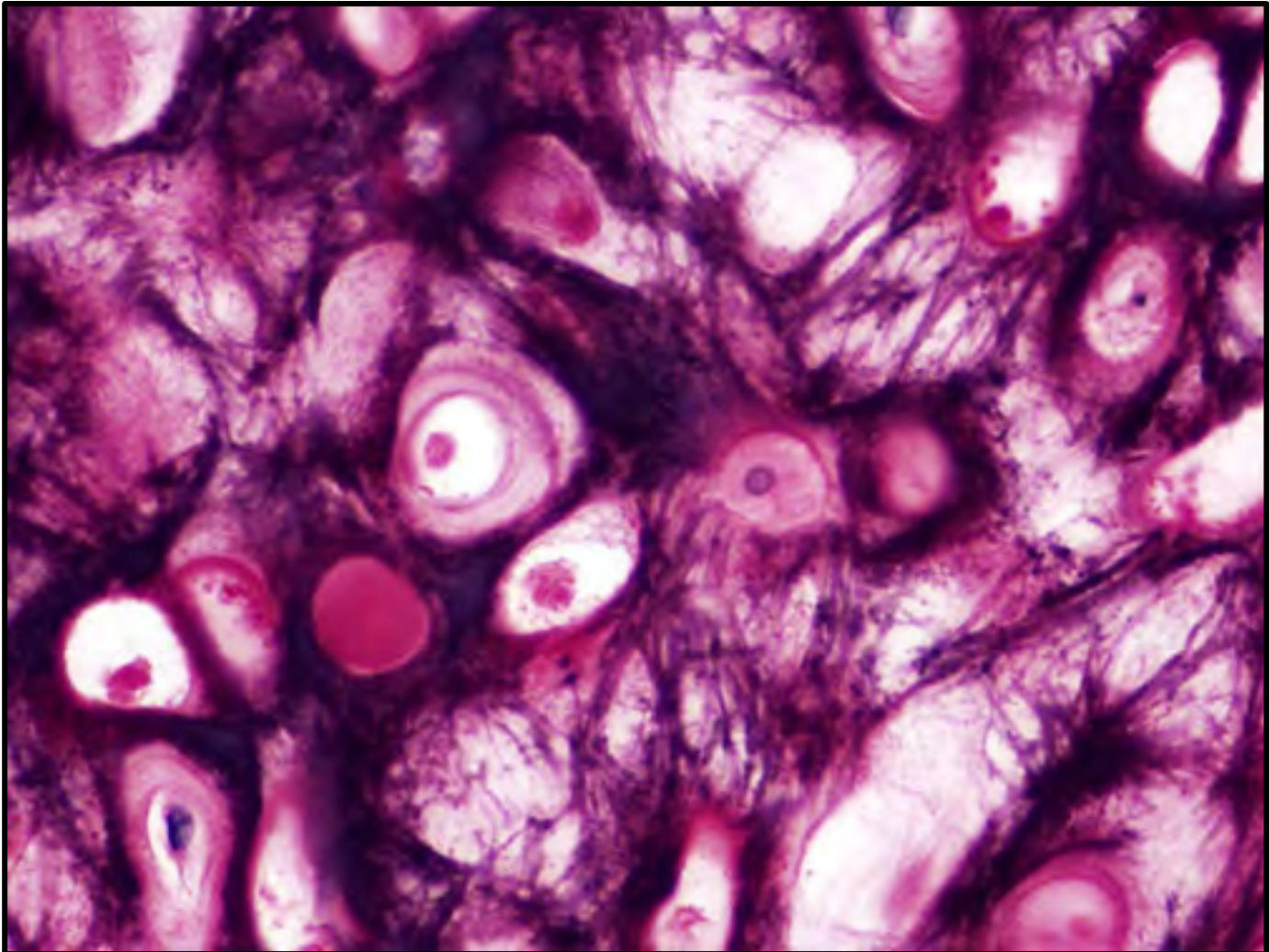

Elastic cartilage

Identify the tissue.



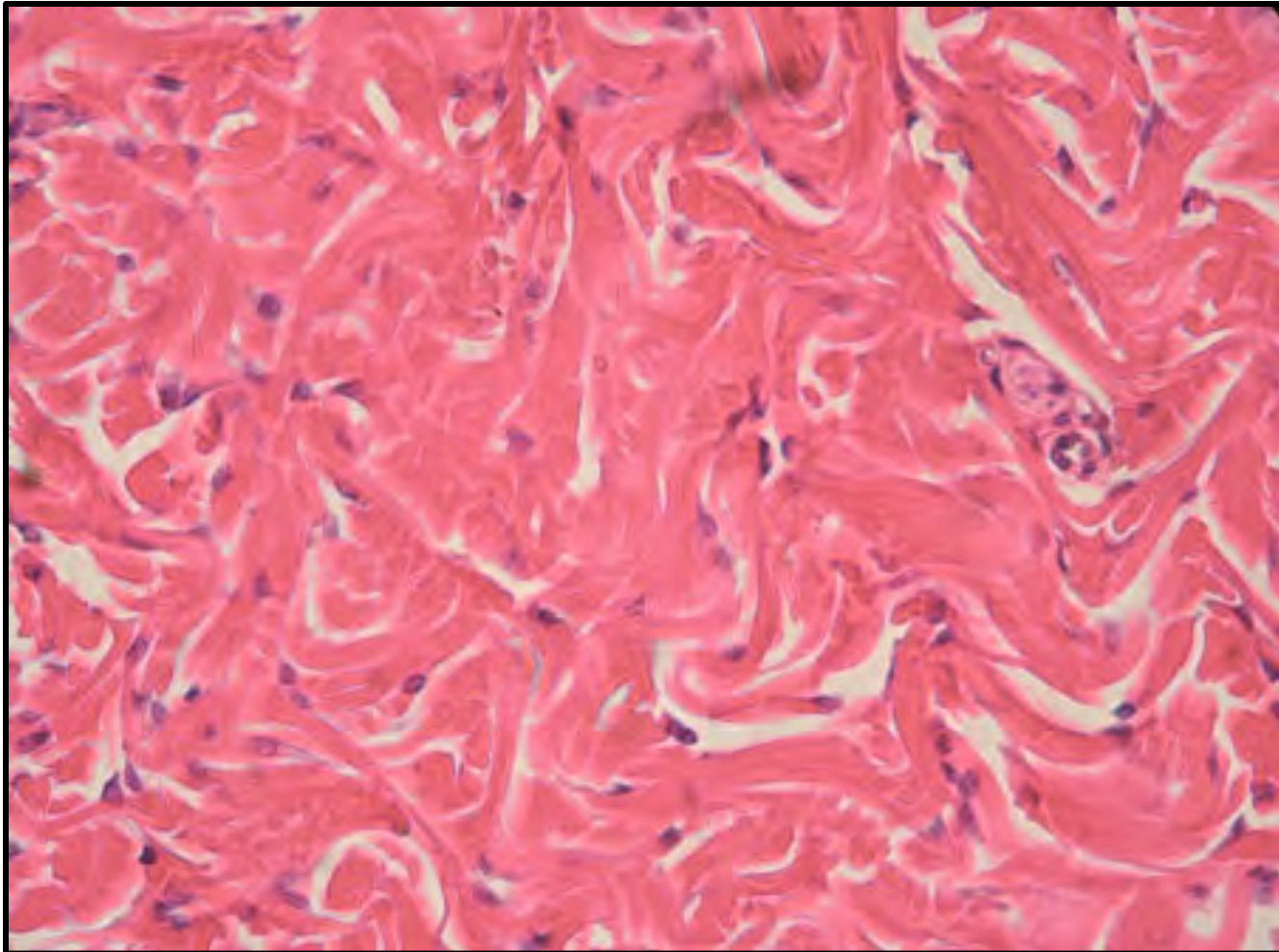

Dense irregular CT

Identify the tissue.



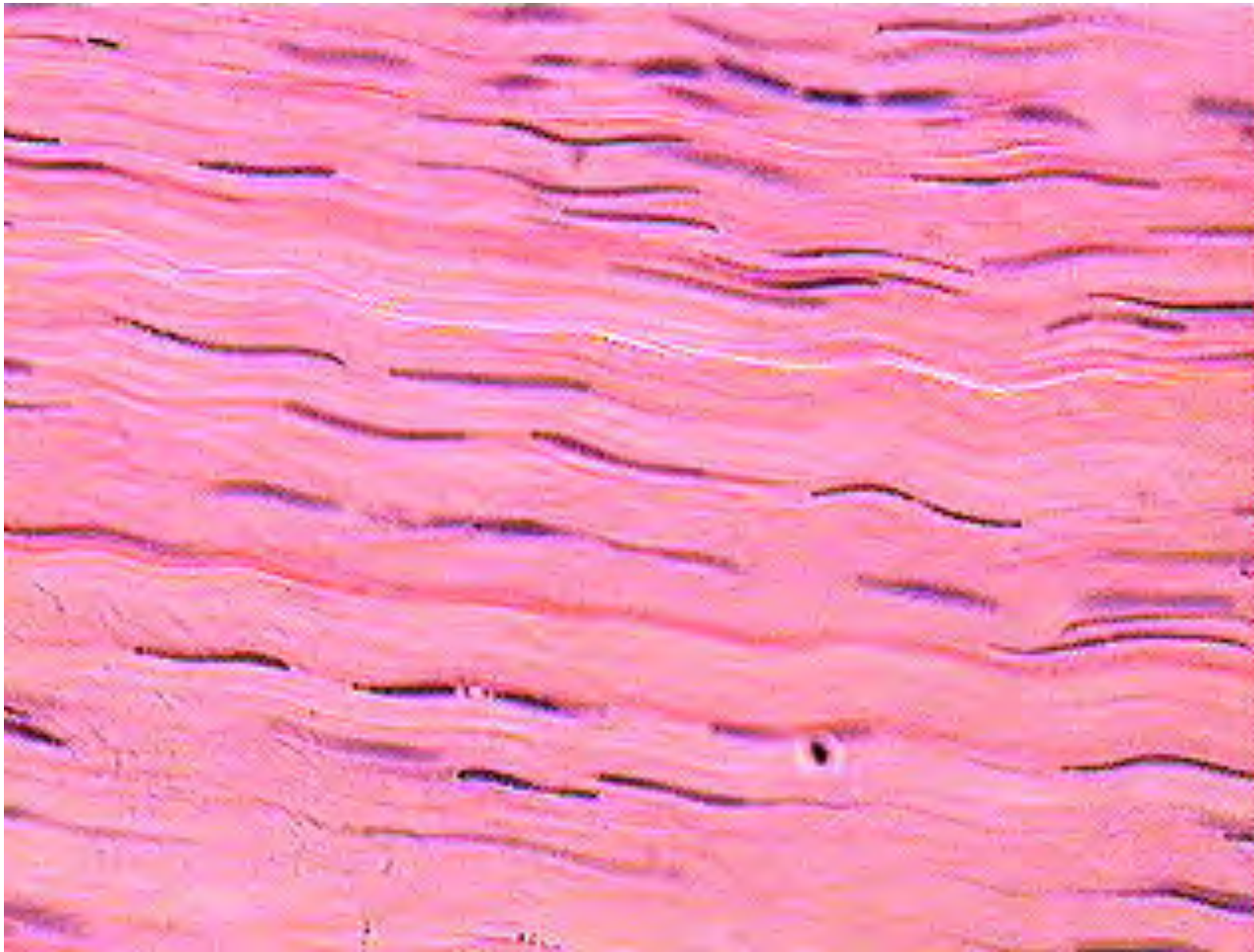

Dense Regular CT

Identify the tissue.



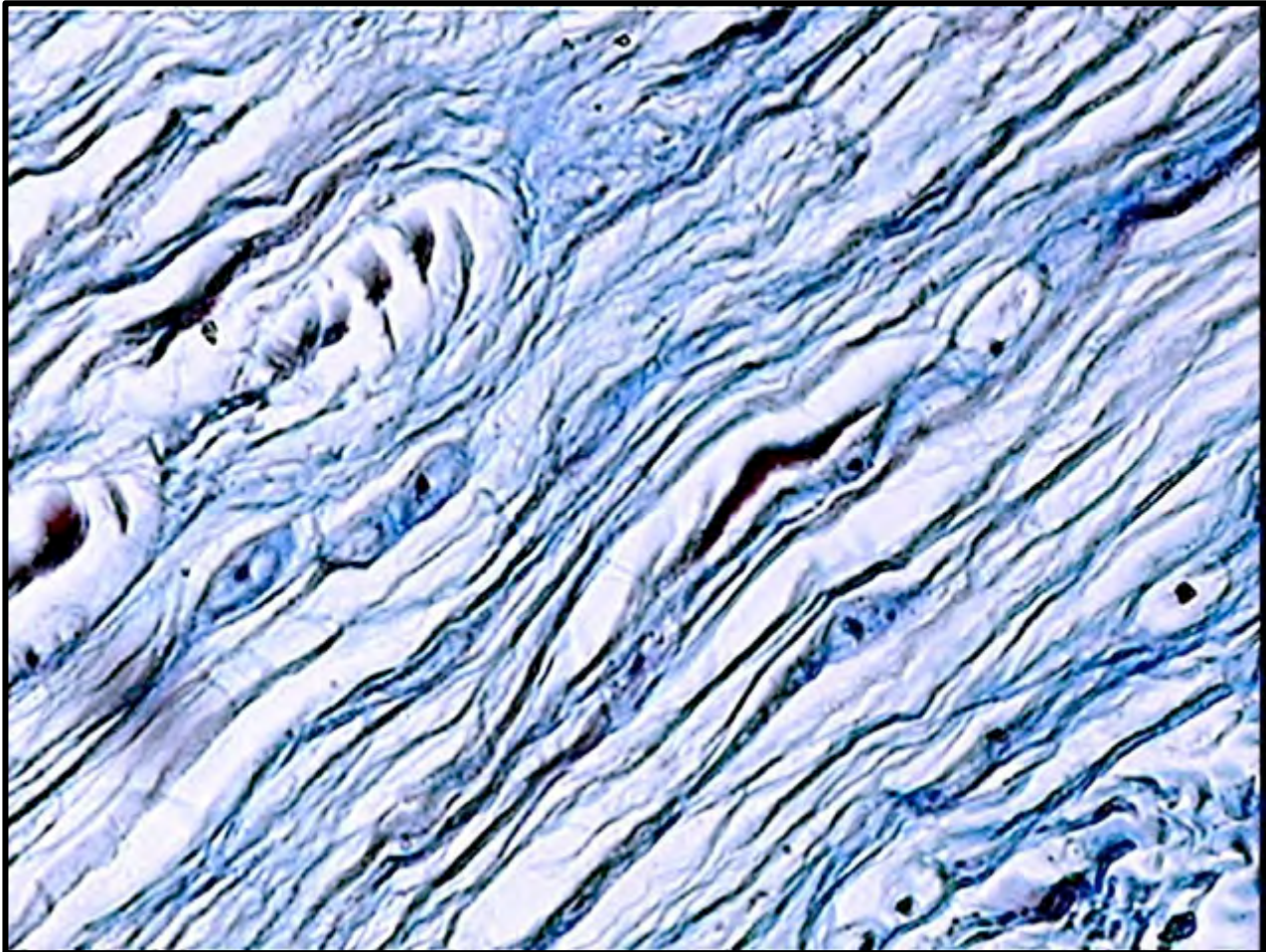

Fibrocartilage

Identify the tissue.



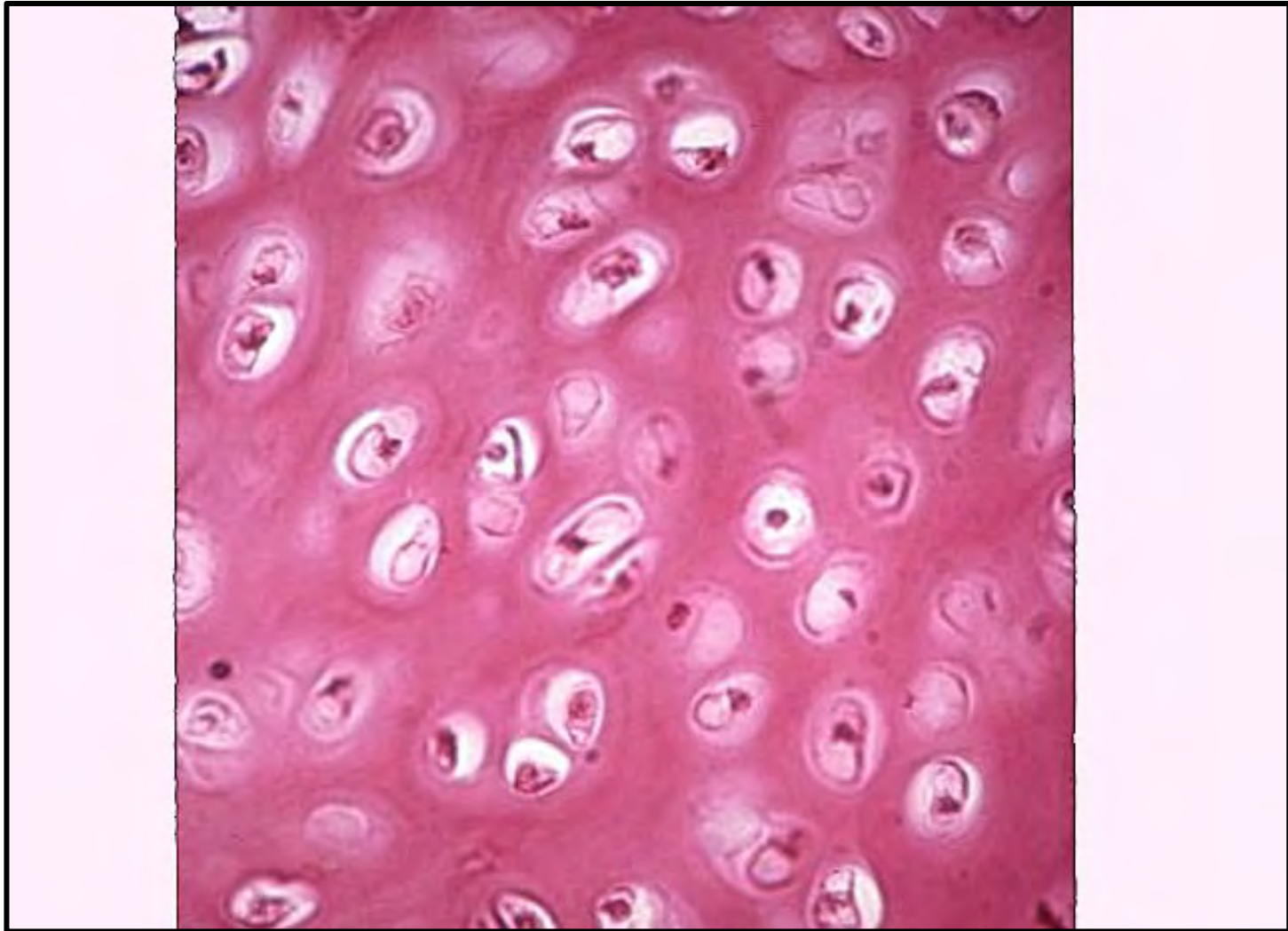

Hyaline Cartilage

Identify the tissue.



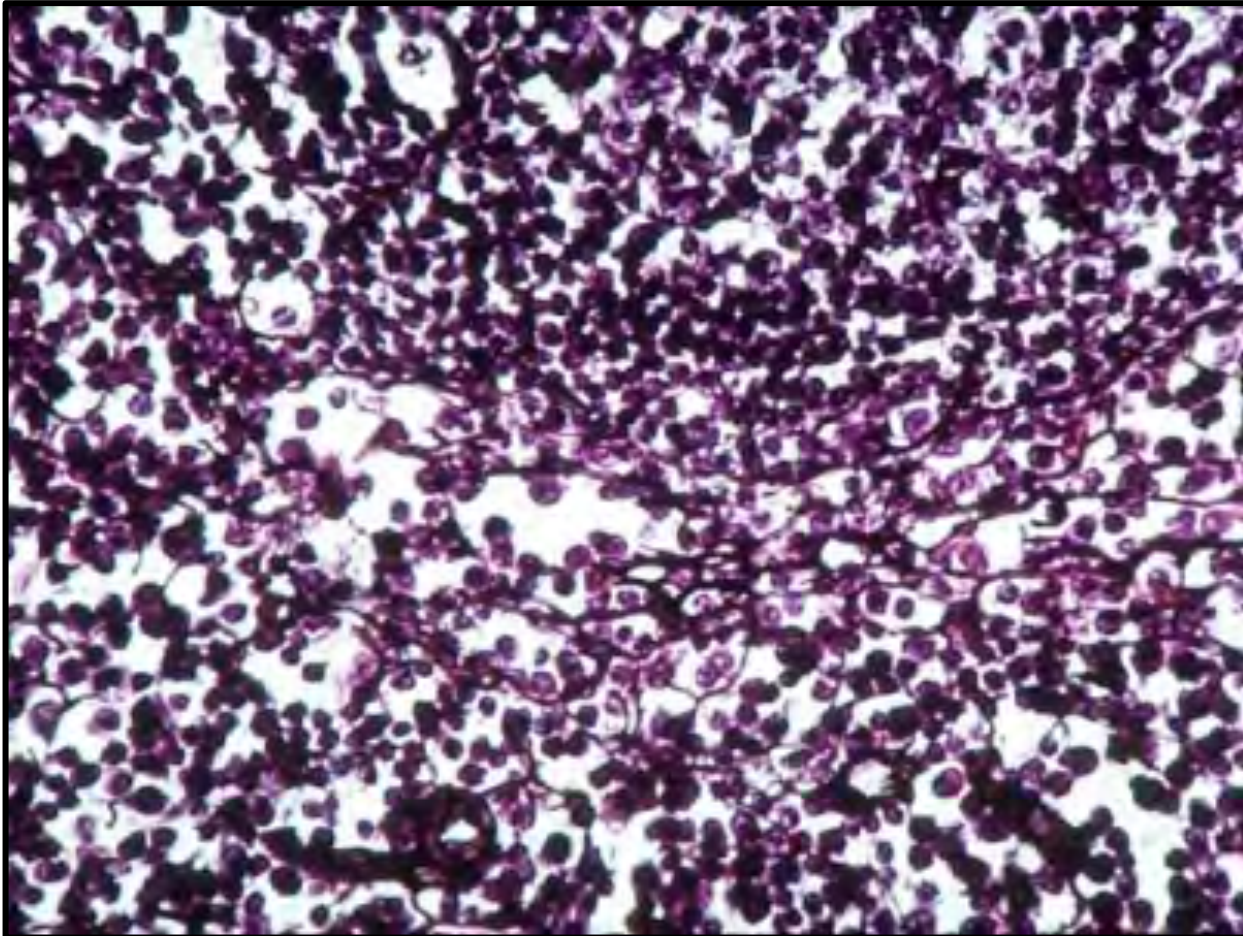

Reticular connective tissue

Identify the tissue.



Skeletal Muscle

Identify the tissue.



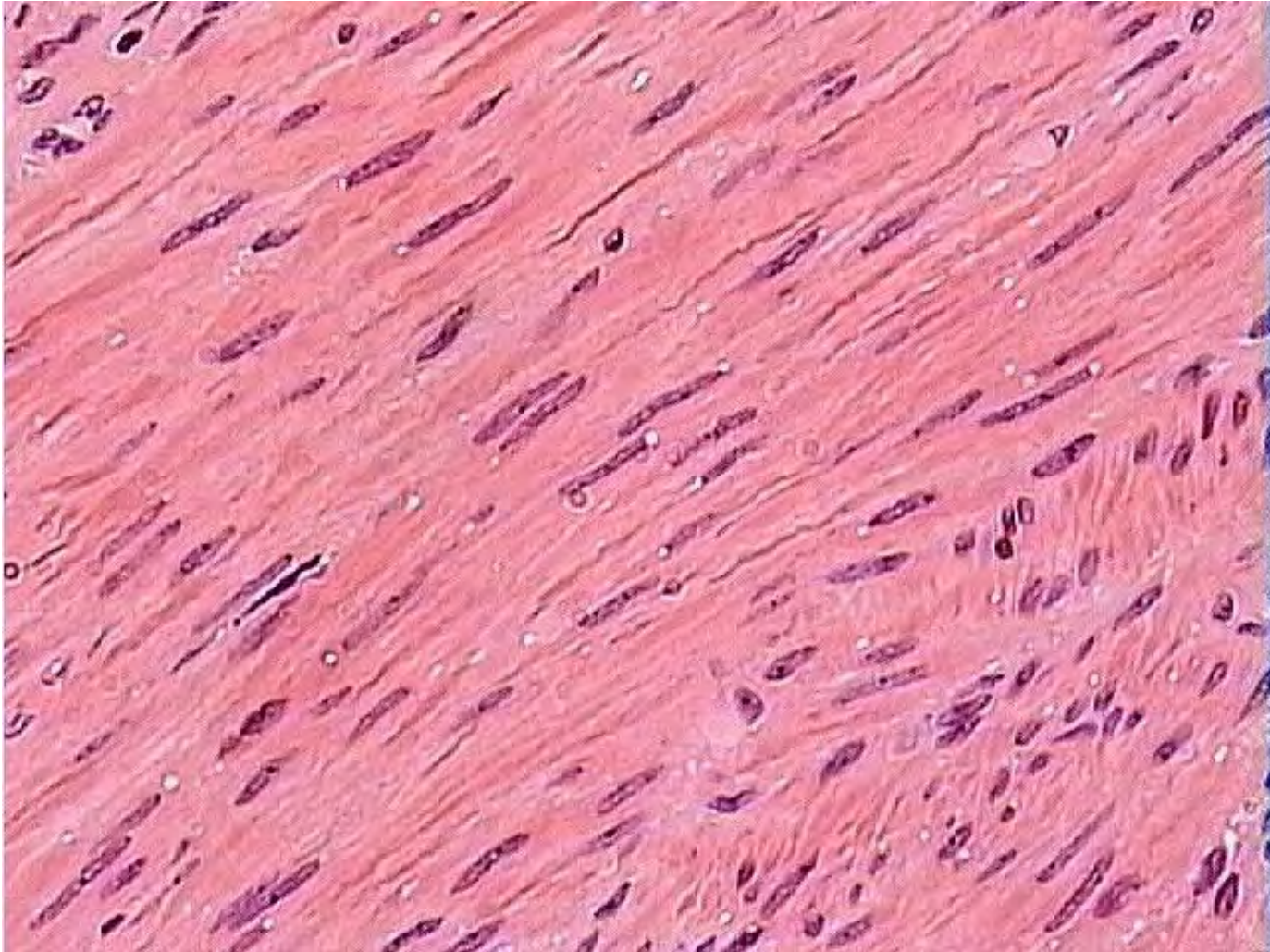

Smooth Muscle

[http://www.histology-world.com/
audioslides/audio.htm](http://www.histology-world.com/audioslides/audio.htm)